World Journal of *Stem Cells*

World J Stem Cells 2020 June 26; 12(6): 406-526





Published by Baishideng Publishing Group Inc

W I S C World Journal of Stem Cells

Contents

Monthly Volume 12 Number 6 June 26, 2020

REVIEW

406 Defining lung cancer stem cells exosomal payload of miRNAs in clinical perspective Aramini B, Masciale V, Haider KH 422 Stem cell-based approaches: Possible route to hearing restoration? Durán-Alonso MB 438 Recent advances of single-cell RNA sequencing technology in mesenchymal stem cell research Zheng G, Xie ZY, Wang P, Wu YF, Shen HY 448 Energy metabolism in cancer stem cells Zhu X, Chen HH, Gao CY, Zhang XX, Jiang JX, Zhang Y, Fang J, Zhao F, Chen ZG 462 Human hair follicle-derived mesenchymal stem cells: Isolation, expansion, and differentiation Wang B, Liu XM, Liu ZN, Wang Y, Han X, Lian AB, Mu Y, Jin MH, Liu JY **MINIREVIEWS** Stem cell therapy for COVID-19 and other respiratory diseases: Global trends of clinical trials 471 Ji HL, Liu C, Zhao RZ 481 Multifaceted p21 in carcinogenesis, stemness of tumor and tumor therapy Xiao BD, Zhao YJ, Jia XY, Wu J, Wang YG, Huang F 488 Strategies for treating oesophageal diseases with stem cells Gao Y, Jin SZ **ORIGINAL ARTICLE Basic Study** 500 Cytotoxicity of nonylphenol on spermatogonial stem cells via phosphatidylinositol-3-kinase/protein kinase

B/mammalian target of rapamycin pathway Lei JH, Yan W, Luo CH, Guo YM, Zhang YY, Wang XH, Su XJ

Retrospective Study

514 High tibial osteotomy with human umbilical cord blood-derived mesenchymal stem cells implantation for knee cartilage regeneration Song JS, Hong KT, Kong CG, Kim NM, Jung JY, Park HS, Kim YJ, Chang KB, Kim SJ

Zaishideng® WJSC | https://www.wjgnet.com

Contents	<i>World Journal of Stem Cells</i> Volume 12 Number 6 June 26, 2020		
ABOUT COVER	Editorial Board Member of <i>World Journal of Stem Cells</i> , Irfan Khan, PhD, Assistant Professor, Stem Cells Lab. P-132, Dr. Panjwani Center for Molecular Medicine and Drug Research, University of Karachi, Karachi 75270, Pakistan		
AIMS AND SCOPE	to provide scho platform to pub communicate th <i>WJSC</i> publishe stem cell biolog stem cells inclue specific stem ce pluripotent ster	n of <i>World Journal of Stem Cells</i> (<i>WJSC, World J Stem Cells</i>) is lars and readers from various fields of stem cells with a blish high-quality basic and clinical research articles and neir research findings online. es articles reporting research results obtained in the field of y and regenerative medicine, related to the wide range of ding embryonic stem cells, germline stem cells, tissue- lls, adult stem cells, mesenchymal stromal cells, induced n cells, embryoid bodies, embryonal carcinoma stem cells, a, hematopoietic stem cells, lymphoid progenitor cells, hitor cells, <i>etc</i> .	
INDEXING/ABSTRACTING	Expanded (also ki Biological Abstrac Reports cites the 2 ranking <i>WJSC</i> as	r indexed in PubMed, PubMed Central, Science Citation Index nown as SciSearch®), Journal Citation Reports/Science Edition, cts, and BIOSIS Previews. The 2019 Edition of Journal Citation 2018 impact factor for <i>WJSC</i> as 3.534 (5-year impact factor: N/A), 16 among 26 journals in Cell and Tissue Engineering (quartile in 94 among 193 journals in Cell Biology (quartile in category Q2).	
RESPONSIBLE EDITORS FOR	-	onic Editor: Yan-Xia Xing	
THIS ISSUE	_	n Department Director: Yun-Xiaojian Wu	
THIS ISSUE	_	n Department Director: Yun-Xiaojian Wu ial Office Director: Jin-Lei Wang	
THIS ISSUE NAME OF JOURNAL World Journal of Stem Cells	_	n Department Director: Yun-Xiaojian Wu	
NAME OF JOURNAL	_	a Department Director: Yun-Xiaojian Wn ial Office Director: Jin-Lei Wang INSTRUCTIONS TO AUTHORS	
NAME OF JOURNAL World Journal of Stem Cells ISSN	_	an Department Director: Yun-Xiaojian Wu ial Office Director: Jin-Lei Wang INSTRUCTIONS TO AUTHORS https://www.wjgnet.com/bpg/gerinfo/204 GUIDELINES FOR ETHICS DOCUMENTS	
NAME OF JOURNAL World Journal of Stem Cells ISSN ISSN 1948-0210 (online) LAUNCH DATE	_	An Department Director: Yun-Xiaojian Wu ial Office Director: Jin-Lei Wang INSTRUCTIONS TO AUTHORS https://www.wignet.com/bpg/gerinfo/204 GUIDELINES FOR ETHICS DOCUMENTS https://www.wignet.com/bpg/GerInfo/287 GUIDELINES FOR NON-NATIVE SPEAKERS OF ENGLISH	
NAME OF JOURNAL World Journal of Stem Cells ISSN ISSN 1948-0210 (online) LAUNCH DATE December 31, 2009 FREQUENCY	_	An Department Director: Yun-Xiaojian Wu ial Office Director: Jin-Lei Wang INSTRUCTIONS TO AUTHORS https://www.wignet.com/bpg/gerinfo/204 GUIDELINES FOR ETHICS DOCUMENTS https://www.wignet.com/bpg/GerInfo/287 GUIDELINES FOR NON-NATIVE SPEAKERS OF ENGLISH https://www.wignet.com/bpg/gerinfo/240 PUBLICATION ETHICS	
NAME OF JOURNAL World Journal of Stem Cells ISSN ISSN 1948-0210 (online) LAUNCH DATE December 31, 2009 FREQUENCY Monthly EDITORS-IN-CHIEF	_	 A Department Director: Yun-Xiaojian Wu A Office Director: Jin-Lei Wang INSTRUCTIONS TO AUTHORS https://www.wignet.com/bpg/gerinfo/204 GUIDELINES FOR ETHICS DOCUMENTS https://www.wignet.com/bpg/GerInfo/287 GUIDELINES FOR NON-NATIVE SPEAKERS OF ENGLISH https://www.wignet.com/bpg/gerinfo/240 PUBLICATION ETHICS https://www.wignet.com/bpg/GerInfo/288 PUBLICATION MISCONDUCT 	
NAME OF JOURNAL World Journal of Stem Cells ISSN ISSN 1948-0210 (online) LAUNCH DATE December 31, 2009 FREQUENCY Monthly EDITORS-IN-CHIEF Carlo Ventura EDITORIAL BOARD MEMBERS	_	 A Department Director: Yun-Xiaojian Wu A Office Director: Jin-Lei Wang INSTRUCTIONS TO AUTHORS https://www.wignet.com/bpg/gerinfo/204 GUIDELINES FOR ETHICS DOCUMENTS https://www.wignet.com/bpg/GerInfo/287 GUIDELINES FOR NON-NATIVE SPEAKERS OF ENGLISH https://www.wignet.com/bpg/gerinfo/240 PUBLICATION ETHICS https://www.wignet.com/bpg/GerInfo/288 PUBLICATION MISCONDUCT https://www.wignet.com/bpg/gerinfo/208 ARTICLE PROCESSING CHARGE 	

© 2020 Baishideng Publishing Group Inc. All rights reserved. 7041 Koll Center Parkway, Suite 160, Pleasanton, CA 94566, USA E-mail: bpgoffice@wjgnet.com https://www.wjgnet.com



World Journal of Stem Cells

Submit a Manuscript: https://www.f6publishing.com

World J Stem Cells 2020 June 26; 12(6): 514-526

DOI: 10.4252/wjsc.v12.i6.514

ISSN 1948-0210 (online)

ORIGINAL ARTICLE

Retrospective Study High tibial osteotomy with human umbilical cord blood-derived mesenchymal stem cells implantation for knee cartilage regeneration

Jun-Seob Song, Ki-Taek Hong, Chae-Gwan Kong, Na-Min Kim, Jae-Yub Jung, Han-Soo Park, Young Ju Kim, Ki Bong Chang, Seok Jung Kim

ORCID number: Jun-Seob Song (0000-0003-3918-4356); Ki-Taek

Hong (0000-0001-6330-5301); Chae-Gwan Kong (0000-0003-4237-4556); Na-Min Kim (0000-0002-8455-1904); Jae-Yub Jung (0000-0003-1246-4710); Han-Soo Park

(0000-0003-0651-2130); Young Ju Kim (0000-0002-8518-8748); Ki Bong Chang (0000-0002-8987-0621); Seok Jung Kim (0000-0002-9116-8786).

Author contributions: Song JS performed the surgeries; Hong KT performed radiological evaluation; Kim NM, Jung JY, and Park HS analyzed the data; Kim YJ performed statistical analysis; Kong CG and Chang KB contributed to the conception of the study and search of the background literature; Kim SJ designed the study and wrote the manuscript.

Institutional review board

statement: This study was reviewed and approved by the institutional review board of the Korea Ministry of Health and Welfare (2019-3100-003). All procedures performed in studies involving human participants were in accordance with the ethical standards of the institutional and/or national research committee and with the 1964 Helsinki Declaration and its later amendments or comparable ethical standards.

Informed consent statement:

Informed consent was obtained

Jun-Seob Song, Ki-Taek Hong, Na-Min Kim, Jae-Yub Jung, Han-Soo Park, Department of Orthopedic Surgery, Gangnam JS Hospital, Seoul 06053, South Korea

Chae-Gwan Kong, Ki Bong Chang, Seok Jung Kim, Department of Orthopedic Surgery, College of Medicine, The Catholic University of Korea, Uijeongbu-si 11765, South Korea

Young Ju Kim, Department of Nursing Education & Administration, Uijeongbu St. Mary's Hospital, The Catholic University of Korea, Uijeongbu-si 11765, South Korea

Corresponding author: Seok Jung Kim, MD, PhD, FRCS, Director, Professor, Surgeon, Department of Orthopedic Surgery, Uijeongbu St. Mary's Hospital, College of Medicine, The Catholic University of Korea, 271, Cheonbo-ro, Uijeongbu-si 11765, Gyeonggi-do, South Korea. peter@catholic.ac.kr

Abstract

BACKGROUND

High tibial osteotomy (HTO) is a well-established method for the treatment of medial compartment osteoarthritis of the knee with varus deformity. However, HTO alone cannot adequately repair the arthritic joint, necessitating cartilage regeneration therapy. Cartilage regeneration procedures with concomitant HTO are used to improve the clinical outcome in patients with varus deformity.

AIM

To evaluate cartilage regeneration after implantation of allogenic human umbilical cord blood-derived mesenchymal stem cells (hUCB-MSCs) with concomitant HTO.

METHODS

Data for patients who underwent implantation of hUCB-MSCs with concomitant HTO were evaluated. The patients included in this study were over 40 years old, had a varus deformity of more than 5°, and a full-thickness International Cartilage Repair Society (ICRS) grade IV articular cartilage lesion of more than 4 cm² in the medial compartment of the knee. All patients underwent second-look arthroscopy during hardware removal. Cartilage regeneration was evaluated macroscopically using the ICRS grading system in second-look arthroscopy. We also assessed the effects of patient characteristics, such as trochlear lesions, age, and lesion size, using patient medical records.



from all individual participants included in the study.

Conflict-of-interest statement: We have no financial relationships to disclose.

Data sharing statement: All data included in the manuscript are available upon request.

Open-Access: This article is an open-access article that was selected by an in-house editor and fully peer-reviewed by external reviewers. It is distributed in accordance with the Creative Commons Attribution NonCommercial (CC BY-NC 4.0) license, which permits others to distribute, remix, adapt, build upon this work non-commercially, and license their derivative works on different terms, provided the original work is properly cited and the use is non-commercial. See: http://creativecommons.org/licen ses/by-nc/4.0/

Manuscript source: Invited manuscript

Received: February 21, 2020 Peer-review started: February 21, 2020 First decision: March 30, 2020 Revised: April 24, 2020 Accepted: May 12, 2020 Article in press: May 12, 2020 Published online: June 26, 2020

P-Reviewer: Grawish M, Labusca L S-Editor: Gong ZM L-Editor: Wang TQ E-Editor: Xing YX



RESULTS

A total of 125 patients were included in the study, with an average age of 58.3 ± 6.8 years (range: 43-74 years old); 95 (76%) were female and 30 (24%) were male. The average hip-knee-ankle (HKA) angle for measuring varus deformity was 7.6° $\pm 2.4^{\circ}$ (range: 5.0-14.2°). In second-look arthroscopy, the status of medial femoral condyle (MFC) cartilage was as follows: 73 (58.4%) patients with ICRS grade I, 37 (29.6%) with ICRS grade II, and 15 (12%) with ICRS grade III. No patients were staged with ICRS grade IV. Additionally, the scores [except International Knee Documentation Committee (IKDC) at 1 year] of the ICRS grade I group improved more significantly than those of the ICRS grade II and III groups.

CONCLUSION

Implantation of hUCB-MSCs with concomitant HTO is an effective treatment for patients with medial compartment osteoarthritis and varus deformity. Regeneration of cartilage improves the clinical outcomes for the patients.

Key words: Allogeneic; Human umbilical cord blood-derived mesenchymal stem cells; Cartilage regeneration; High tibial osteotomy; Osteoarthritic knees; Arthroscopy

©The Author(s) 2020. Published by Baishideng Publishing Group Inc. All rights reserved.

Core tip: This is the first study to evaluate clinical outcomes and cartilage regeneration *via* second-look arthroscopy after implantation of human umbilical cord blood-derived mesenchymal stem cells (hUCB-MSCs) with concomitant high tibial osteotomy (HTO) for treatment of osteoarthritic knee with varus deformity. HTO treatment of medial compartment osteoarthritis of the knee with varus deformity alone does not sufficiently repair arthritic joints. However, HTO decreases pressure in the medial compartment, providing an environment in which damaged cartilage can be regenerated *via* implantation of allogenic hUCB-MSCs. hUCB-MSC implantation with HTO is an effective treatment for patients with osteoarthritis of the knee with varus deformity, leading to improved clinical outcomes.

Citation: Song JS, Hong KT, Kong CG, Kim NM, Jung JY, Park HS, Kim YJ, Chang KB, Kim SJ. High tibial osteotomy with human umbilical cord blood-derived mesenchymal stem cells implantation for knee cartilage regeneration. *World J Stem Cells* 2020; 12(6): 514-526 **URL**: https://www.wjgnet.com/1948-0210/full/v12/i6/514.htm **DOI**: https://dx.doi.org/10.4252/wjsc.v12.i6.514

INTRODUCTION

Increased load bearing on the medial compartment of the knee joint in varus deformity, abnormally activates chondrocytes, osteoblasts, and synoviocytes. These cells, then, aberrantly secrete several inflammatory-response proteins and matrix-degrading enzymes, thereby contributing to the gradual progression of medial compartment osteoarthritis (MCOA)^[1-4]. High tibial osteotomy (HTO), a well-established method for treating MCOA, provides an environment in which damaged cartilage can be regenerated *via* decreased medial compartment pressure^[5-7]. HTO alone offers excellent short- and mid-term outcomes, however, these outcomes tend to deteriorate over time^[6-10]. Cartilage regeneration procedures, such as microfracture (MFx) and autologous chondrocyte implantation (ACI) with concomitant HTO, may improve long-term outcomes in this patient population^[11-17]. Although MFx and ACI are widely used for cartilage regeneration, they are not suitable for osteoarthritis (OA) therapy^[18-20].

Injection or implantation of mesenchymal stem cells (MSCs) with concomitant HTO has been reported to regenerate cartilage in MCOA^[21-24]. MSCs can be obtained from the bone marrow (BM), synovium, adipose tissue, and umbilical cord. These cells possess anti-inflammatory, anti-apoptotic, and anti-fibrotic properties. Moreover, MSCs facilitate chondrogenesis, demonstrate a remarkable safety profile without tumorigenecity, and have been shown to improve clinical outcomes in patients with OA^[25-31]. Among the variously sourced MSCs, human umbilical cord blood-derived MSCs (hUCB-MSCs) have shown superior cartilage repair without bone formation or



degeneration of the repaired cartilage^[32,34]. hUCB-MSCs are additionally advantageous because of their high expansion capacity, non-invasive harvesting, and hypoimmunogenicity. Moreover, as hUCB-MSCs are an allogeneic cell source, they are produced as an off-the-shelf product, and can supply sufficiently high numbers of pure stem cells with respect to the cartilage defect area being treated^[35-37]. However, reports on the clinical application of hUCB-MSCs are scarce, and no studies have examined the use of hUCB-MSCs with concomitant HTO^[38,39].

To demonstrate whether regenerated cartilage affects clinical outcomes, herein we retrospectively evaluated clinical outcomes and cartilage regeneration *via* second-look arthroscopy following implantation of hUCB-MSCs with concomitant HTO. In addition, we investigated whether patient characteristics, such as articular cartilage lesions on the patellofemoral joint, age, and cartilage defect size, influence clinical outcomes.

MATERIALS AND METHODS

Participants and study design

We retrospectively reviewed the medical records of patients who underwent secondlook arthroscopy during hardware removal after receiving implantation of hUCB-MSCs with concomitant HTO for the treatment of MCOA between January 2014 and November 2016. The study protocol was approved by the institutional review board of Korea Ministry of Health and Welfare (2019-3100-003). The patients included in this study were over 40 years old, and had a varus deformity of more than 5° and a fullthickness International Cartilage Repair Society (ICRS) grade IV articular cartilage lesion of more than 4 cm² in the medial compartment of the knee^[40] (Figures 1 and 2A). Patients with grade IV OA of the medial compartment (identified by radiological assessment according to Kellgren and Lawrence system^[41]), knee ligament injuries, metabolic arthritis, joint infections, and articular cartilage lesions at the lateral compartment were excluded. Herein, we evaluated clinical outcomes 3 years postsurgery and assessed cartilage regeneration via second-look arthroscopy. Effects of regenerated cartilage on clinical outcomes were evaluated after classification according to the ICRS grading system. We also assessed the effects of patient characteristics such as patient age, presence of a trochlear lesion, and lesion size of medial femoral condyle (MFC) from the patient's medical records.

Preparation of hUCB-MSCs

CARTISTEM[®] (Medipost, Seongnam-si, Gyeonggi-do, South Korea), an off-the-shelf medicinal product for cartilage regeneration, was used in the study. This product, which consists of 1.5 mL hUCB-MSCs (7.5×10^6 cells/vial) and 4% hyaluronic acid (HA) hydrogel, was approved for cartilage regeneration by the Korea Food and Drug Administration in January 2012. The therapeutic dose is 500 µL/cm² as specified in the manufacturer's instructions. Preoperatively, the cartilage defect size was measured by magnetic resonance imaging (MRI), and the therapeutic dose was determined. After combining hUCB-MSCs with 4% HA hydrogel using a spatula, the mixture was transferred into a 5-mL syringe for implantation into the defect.

Surgical procedure and postoperative management

All surgical procedures, including diagnostic arthroscopy, synovectomy, excision of degenerative menisci tears, microfracture, and HTO, were performed by a single surgeon. After completion of the arthroscopic procedure, the fluid was washed out, and arthroscopic instruments were removed from the joint. A 5-7 cm longitudinal incision was made on the medial parapatellar area, and the medial femoral condyle (MFC) was exposed by dissecting the medial patellofemoral ligament and joint capsule. The damaged cartilage was removed using a curette, and sclerotic bone on the surface of the femoral condyle was removed using a burr. For implantation of hUCB-MSCs, multiple holes (4 mm in diameter and 4 mm in depth) were made in cartilage defects, and the space between the holes was drilled using a 2-mm-thick Kirschner wire. Irrigation was used to remove intra-articular debris. The hUCB-MSC and HA hydrogel mixture was then implanted into the holes and articular surface (Figure 3A-C). After implantation of hUCB-MSC, open-wedge HTO was performed using an anatomical locking metal-block plate (Ohtofix; Ohtomedial CO. Ltd., Goyang-si, South Korea)^[42]. All knees underwent uniplanar osteotomy aiming to correct the mechanical axis to approximately 62% lateral to the tibial plateau^[43] (Figure 2B). After surgery, patients were encouraged to perform isometric quadricep/hamstring exercise and straight leg-raises, however, knee flexion was limited to 90° for 4 wk. Partial weight-bearing began after 4 wk, and full weight-



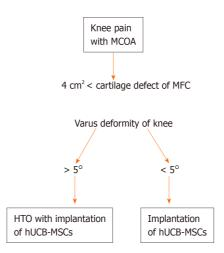

Figure 1 Flow chart of selection criteria. MCOA: Medial compartment osteoarthritis; MFC: Medial femoral condyle; HTO: High tibial osteotomy; hUCB-MSCs: Human umbilical cord blood-derived mesenchymal stem cells.

bearing was permitted at week 6.

Clinical outcome assessment

The clinical outcomes of all patients were evaluated preoperatively, as well as at 1 year, 2 years, and 3 years postoperatively. The guidelines of the International Knee Documentation Committee (IKDC) were used to evaluate knee function and sport activity^[44], while the Western Ontario and McMaster Universities Osteoarthritis Index (WOMAC) score was used to evaluate OA^[45]. Scores obtained using visual analog scales (VAS) were also used to assess pain.

Cartilage regeneration evaluation using second-look arthroscopy

All patients underwent second-look arthroscopy during hardware removal. Cartilage regeneration was evaluated macroscopically using the ICRS grading system in second-look arthroscopy^[40]. According to the ICRS grading system, grade I is considered normal, grade II considered nearly normal, grade III abnormal, and grade 4 severely abnormal.

Statistical analysis

Statistical analyses were performed using SPSS version 23.0 (SPSS, Chicago, IL, United States) with significance defined as P < 0.05. All data are presented as the mean \pm standard deviation. IKDC, WOMAC, and VAS scores were applied as the primary dependent variables in clinical outcomes. Wilcoxon signed-rank test was performed to compare the preoperative and postoperative state of articular cartilage in the patient cohort. Kruskal-Wallis test was performed to compare three or more variables. Mann-Whitney *U* test with Bonferroni adjustment was used for post-hoc comparison. Mann-Whitney *U* test was used to compare cartilage regeneration in patients with trochlear lesions *vs* patients without trochlear lesions. Simple regression analysis was performed to identify the effects of age and lesion size on clinical outcomes. The statistical methods used in this study were reviewed by Dr. Young Ju Kim from the Department of Statistics at the Catholic University of Korea.

RESULTS

In this study, 125 patients with an average age of 58.3 ± 6.8 years (range: 43-74 years old) were included, of whom 95 (76%) were female and 30 (24%) were male. The average body mass index (BMI) was 25.6 ± 2.7 kg/m² (range: 19.2-35.5 kg/m²) and average hip-knee-ankle (HKA) angle for measuring varus deformity was $7.6^{\circ} \pm 2.4^{\circ}$ (range: 5.0° -14.2°). Seventy-three (58.4%) patients had trochlear lesions, while the remaining 52 (41.6%) did not (Table 1).

Second-look arthroscopic findings

Postoperative second-look arthroscopy with hardware removal was performed at 20.2 \pm 6.5 mo (range: 8-38 mo) post-surgery. In second-look arthroscopy, the MFC cartilage status was as follows: 73 (58.4%) patients with ICRS grade I, 37 (29.6%) with ICRS grade II, and 15 (12%) with ICRS grade III. No patients had ICRS grade IV (Figure 4A-F) (Table 1).



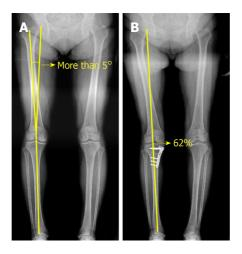

Figure 2 High tibial osteotomy. A: High tibial osteotomy was performed at a hip-knee-ankle angle of 5° or more; B: The mechanical axis was corrected to approximately 62% lateral to the tibial plateau.

Clinical outcome according to the ICRS grading system

Clinical results were analyzed by classifying patient groups according to the ICRS grading system. In the ICRS grade I group, the preoperative IKDC score was 28.4 ± 7.4 (range: 10.3-43.7) and increased to 59.3 ± 8.7 (range: 40.8-82.8), 64.3 ± 9.2 (range: 44.8-90.8), and 68.1 ± 10.8 (range: 40.2-90.8) at 1-, 2-, and 3-year follow-up, respectively (P < 0.001 for both 1- and 2-year follow-up; P = 0.001 for the final follow-up). The WOMAC score decreased from 45.1 ± 11 (range: 22.79) preoperatively to 11.0 ± 6.9 (range: 2-39), 8.4 ± 6.0 (range: 0-28), and 6.5 ± 6.0 (range: 0-33) at 1-, 2-, and 3-year follow-up, respectively (P < 0.001 for both 1- and 2-year follow-up; P = 0.003 at 3-year follow-up). The VAS score also decreased from 7.6 ± 1.4 (range: 4-10) preoperatively to 2.1 ± 1.7 (range: 0-7), 1.5 ± 1.4 (range: 0-6), and 1.1 ± 1.5 (range: 0-33) at 1-, 2-, and 3-year follow-up, respectively (P < 0.001 at both 1- and 2-year follow-up; P = 0.004 at 3-year follow-up.

All clinical outcomes in the ICRS grade I group improved significantly over time. In the ICRS grade II group, the IKDC score increased from 30.1 ± 7.2 (range: 16.1-54.0) preoperatively to 52.4 ± 10.7 (range: 29.9-70.1), 58.6 ± 11.1 (range: 40.5-82.8), and 61.0 ± 11.3 (range: 43-90.8) at 1-, 2-, and 3-year follow-up, respectively (*P* < 0.001 for both 1and 2-year follow-up; *P* = 0.063 for 3-year follow-up). The WOMAC score decreased from 41.9 ± 9.2 (range: 30-64) preoperatively to 16.8 ± 8.5 (range: 5-40), 13.4 ± 8.2 (range: 1-39), and 10.5 ± 5.6 (range: 0-22) at 1-, 2-, and 3-year follow-up, respectively (P < 0.001 for 1-year follow-up; P = 0.001 for 2-year follow-up; P = 0.002 for 3-yearfollow-up). The VAS score decreased from 7.5 ± 1.1 (range: 6-10) preoperatively to 3.0 \pm 1.6 (range: 0–7), 2.7 \pm 1.8 (range: 0–8), and 2.0 \pm 1.4 (range: 0-4) at 1- (P < 0.001), 2-(P=0.229), and 3-year (P=0.019) follow-up, respectively. In the ICRS grade III group, the IKDC score increased from 29.2 ± 8.1 (range: 11.4-43.6) preoperatively to 54.8 ± 7.1 (range: 45.2–70.1), 55.0 ± 8.0 (range: 40.4-75.9), and 59.3 ± 5.8 (range: 45.8–72.4) at 1-, 2-, and 3-year follow-up, respectively (P = 0.001, P = 0.842, and P = 0.047, respectively). The WOMAC score decreased from 44.3 ± 12.2 (range: 29–76) preoperatively to $17.6 \pm$ 5.1 (range: 10-26), 17.3 ± 7.4 (range: 4-30), and 12.6 ± 8.3 (range: 1-28) at 1-, 2-, and 3year follow-up, respectively (P = 0.001, P = 0.607, and P = 0.018, respectively). The VAS score decreased from 7.7 \pm 0.8 (range: 6–9) preoperatively to 3.3 \pm 1.2 (range: 1-6), 3.1 ± 1.2 (range: 1-5), and 2.6 ± 0.9 (range: 1-4) at 1-, 2-, and 3-year follow-up, respectively (P = 0.001, P = 0.658, and P = 0.103, respectively).

Preoperative scores showed no significant differences among the groups of patients (IKDC, WOMAC, and VAS; P = 0.610, P = 0.275, and P = 0.817, respectively). However, postoperative scores showed significant differences among patient groups at all the time points of follow-up (IKDC score: P = 0.005 at 1 year, and P < 0.001 at 2 and 3 years; WOMAC score: P < 0.001 at all follow-up time points; VAS score: P = 0.002 at 1 year, all scores in the ICRS grade I group improved more than those of the ICRS grade II and III groups; IKDC scores of the ICRS grade II group did not differ significantly from those of the ICRS grade II group differed significantly from that of the ICRS grade II group at 1-year follow-up; however, IKDC scores of other groups did not differ significantly at 1-year follow-up (Table 2).

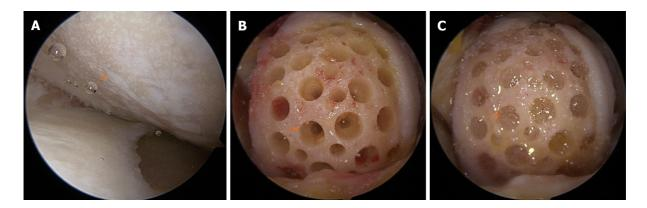

Figure 3 Arthroscopic findings of stem cell implantation procedures. A: Medial compartment osteoarthritis (arrow) in a 61-year-old woman; B: Multiple holes, 4 mm in diameter and 4 mm in depth (arrow), were drilled using a drill bit; C: Human umbilical cord blood-derived mesenchymal stem cells were mixed with hyaluronic acid hydrogel and implanted in the holes (arrow).

Clinical outcomes according to patient characteristics

Preoperative VAS scores differed significantly between the trochlear lesion group and the non-lesion group (P = 0.046); however, no significant differences in outcomes observed between these two groups at 1, 2, and 3 years postoperatively (P > 0.05 for all time points) (Table 3). Similarly, the WOMAC and IKDC scores did not differ significantly between the trochlear lesion group and the non-lesion group (P > 0.05 for all time points). The preoperative WOMAC score increased with increasing age (P < 0.001) but did not affect other outcomes (P > 0.05 for all). The lesion size of the MFC did not affect the IKDC score (P > 0.05 for all follow-up time points). The preoperative WOMAC score increased significantly with increased lesion size but did not affect the postoperative WOMAC score (P < 0.001 for preoperative WOMAC, and P > 0.05 for postoperative WOMAC). The VAS score increased significantly with increased lesion size at the preoperative stage (P < 0.001). However, there was no significant difference in postoperative outcomes (P > 0.05) (Table 4).

DISCUSSION

The results obtained in this study show that cartilage was regenerated to ICRS grade III or better in all cases after implantation of hUCB-MSCs with concomitant HTO. Jung et al^[7] showed that cartilage was regenerated in MFC and MTP in second-look arthroscopy after medial opening-wedge HTO without any cartilage regeneration surgery. Although regenerated cartilage is mostly immature, we believe that reduced joint loading of the medial compartment after HTO provides an environment in which cartilage is regenerated. Accordingly, implantation or injection of MSCs with concomitant HTO has been used to enhance insufficient cartilage regeneration. Wong et al^[23] investigated the injection of BM-derived MSCs with HA 3 weeks after MFx with HTO. They reported improved short-term outcomes, as well as magnetic resonance observation of cartilage repair tissue (MOCART) scores compared with those of the control group. Koh $et al^{[24]}$ compared a group treated with an injection of platelet-rich plasma (PRP) and concomitant HTO to a group treated with a dose of platelet-rich plasma (PRP), HTO, and an additional infusion of adipose-tissue-derived MSCs. Their results demonstrated that the group receiving MSC injection showed improved cartilage recovery and clinical outcomes compared with the group receiving a PRP injection only^[24]. Kim et al^[22] confirmed that injection of adipose tissuederived MSCs in 50 patients of MCOA improved clinical outcomes more than did HTO alone. Although we have not included a control group, we show that regenerated cartilage affected clinical outcomes in patients with varus deformity of more than 5° and full-thickness articular cartilage lesion of ICRS grade IV with more than 4 cm² in the medial compartment of the knee.

Regenerated cartilage in the ICRS grades I, II, and III groups improved the clinical outcomes of these patients, with the ICRS grade I group showing the best clinical outcomes among the three groups. Indeed, all scores in the ICRS grade I group improved over time compared with those of the ICRS grade II and III groups. These results indicate that cartilage regeneration *via* hUCB-MSCs implantation with concomitant HTO, is an effective approach to cartilage regeneration. In our present study, the regeneration status of articular cartilage in 73 (58.4%) patients, assessed *via* second-look arthroscopy, was judged to be ICRS grade I and accounted for the largest



Patients	<i>n</i> = 125		
Age, yr	58.3 ± 6.8		
Sex, female/male	95 (76%)/30 (24%)		
Lesion size, cm ²	6.9 ± 2		
HKA angle, degree	7.6 ± 2.4		
Trochlear lesion			
With lesion	73		
Without lesion	52		
Second look arthroscopic findings			
ICRS grade I	73		
ICRS grade II	37		
ICRS grade III	15		

HKA: Hip-knee-ankle; ICRS: International Cartilage Repair Society.

proportion of the patients. Although some patients presented with partially regenerated cartilage, none showed a lack of cartilage regeneration (ICRS grade IV). We did not perform a histological examination to avoid damaging the regenerated cartilage in these patients. However, in patients with large chondral lesions, the regenerated cartilage fully covered the lesions, and showed adequate thickness and elasticity as assessed *via* palpation with a probe during second-look arthroscopy. Similarly, Park *et al*^[86] reported that hyaline-like cartilage was regenerated after hUCB-MSCs implantation in patients with OA, resulting in improved clinical outcomes in these patients.

Although the mechanisms involved in hUCB-MSC-mediated cartilage regeneration are only partially characterized^[46-48], it is clear that hUCB-MSC-based strategies are effective in treating patients with OA. Allogeneic hUCB-MSCs are not only standardized as off-the-shelf medicinal products, but also non-invasively yield a sufficient number of stem cells that can be applied according to the size of the cartilage lesion. Jo *et al*^[49] reported that patients with OA showed reduced pain levels and improved function after being treated with a high dose of adipose tissue-derived MSCs $(1.0 \times 10^8 \text{ cells})$ compared with a low $(1.0 \times 10^7 \text{ cells})$ or moderate dose $(5.0 \times 10^7 \text{ cells})$ administered intra-articularly. In addition, the cartilage defect area was regenerated into hyaline-like cartilage in the high dose group. However, the number of stem cells with respect to defect sizes has not been standardized and requires further investigation.

We also investigated whether patient age, presence of trochlear lesion, and size of lesion of MFC influenced clinical outcomes in patients with varus deformity. Several studies have shown that although OA is exacerbated by increased pressure in the patellofemoral (PF) joint after HTO, this process does not deteriorate clinical results or affect anterior knee pain^[50,51]. In our present study, patients with trochlear lesions showed significantly increased preoperative VAS scores compared to those without trochlear lesions; however, there were no differences in other scores between these two patient groups. The results of our present study show that implantation of hUCB-MSCs into the trochlea exerted a positive effect on cartilage regeneration. However, further studies are required to evaluate cartilage regeneration in the trochlea after hUCB-MSCs implantation with concomitant HTO. Furthermore, the preoperative WOMAC scores were the only variable affected by advanced patient age. Autologous sources of MSCs such as adipose tissue and BM are age-dependent^[52-54]; however, hUCB-MSCs maintain cell quality regardless as it is a cell therapy product. Finally, increased lesion size caused a subsequent increase in the preoperative VAS and WOMAC scores, but it did not affect other postoperative scores. These results indicate that implantation of hUCB-MSCs with concomitant HTO was applicable in patients with trochlear lesions and may even be a viable treatment option in patients with older or more extensive lesions.

Certain limitations were noted in this study. First, it was retrospective and did not include a control group. However, the presence of regenerated cartilage was confirmed *via* second-look arthroscopy in all the 125 patients. We also evaluated how the status of regenerated cartilage affected clinical outcomes. Thus, we can suggest the necessity of cartilage repair procedure during HTO. Second, although the presence of regenerated cartilage was confirmed visually and palpated using a probe, it was not

ishideng® WJSC https://www.wjgnet.com

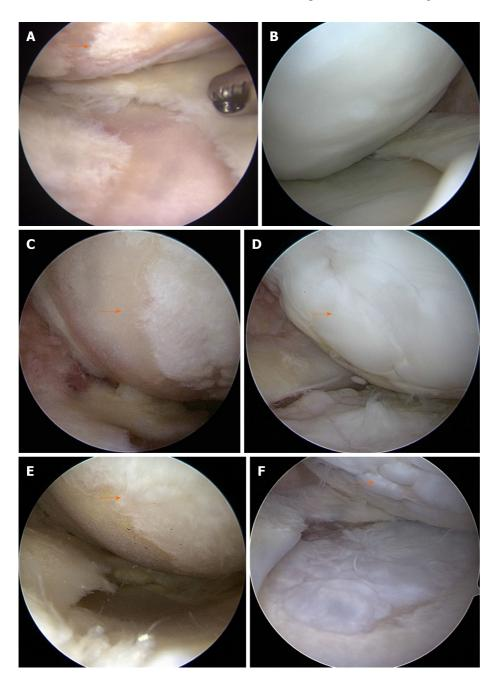

Figure 4 Second-look arthroscopic findings. A: Cartilage lesions classified as International Cartilage Repair Society (ICRS) grade IV in the medial femoral condyle (MFC) (arrow) and tibial plateau in a 61-year-old female patient; B: Cartilage was regenerated to ICRS grade I (arrow) ^{via} second-look arthroscopy, performed 13 mo after the initial operation; C: A cartilage lesion classified as ICRS grade IV in the MFC (arrow) of a 52-year-old male patient; D: Cartilage was regenerated to ICRS grade II (arrow) via second-look arthroscopy, performed 22 mo after the initial operation; E: A cartilage lesion of ICRS grade IV in the MFC (arrow) of a 68-year-old female patient; F: Cartilage was regenerated to ICRS grade III (arrow) via second-look arthroscopy, performed 22 mo after the initial operation; E: A cartilage lesion of ICRS grade IV in the MFC (arrow) of a 68-year-old female patient; F: Cartilage was regenerated to ICRS grade III (arrow) via second-look arthroscopy, performed 16 mo after the initial operation.

evaluated histologically as that would have required a biopsy, which could damage the regenerated cartilage. Finally, a second-look arthroscopy was performed during hardware removal at an average time of 20.2 ± 6.5 mo post-surgery. This was a relatively short-term evaluation considering that cartilage remodeling requires an extended period of time. However, reducing the pressure in the medial compartment *via* HTO would preserve the regenerated cartilage and allow it to remain intact over time.

In conclusion, our results show that the implantation of hUCB-MSCs with concomitant HTO was an effective treatment option for patients with MCOA. We confirmed that regenerated cartilage improved clinical outcomes in this patient population. In addition, our results suggest that the presence of the trochlear lesions, the advanced age of the patient, or large cartilage lesions did not significantly affect clinical outcomes in patients with MCOA undergoing HTO with hUCB-MSCs implantation.

Jaishideng® WJSC | https://www.wjgnet.com

Song JS et al. hUCB-MSCs implantation with HTO for cartilage regeneration

Table 2 Clinical outcomes according to the International Cartilage Repair Society grading system

	ICRS grade I (<i>n</i> = 73)	ICRS grade II (n = 37)	ICRS grade III (<i>n</i> = 15)	P value ¹	Post hoc⁵
				r value	r ust nut
IKDC					
Preoperative	28.4 ± 7.4	30.1 ± 7.2	29.2 ± 8.1	0.610	
1 yr	59.3 ± 8.7	52.4 ± 10.7	54.8 ± 7.1	0.005	$\mathrm{I} > \mathrm{II} = \mathrm{III}, \mathrm{I} = \mathrm{III}$
2 yr	64.3 ± 9.2	58.6 ± 11.1	55.0 ± 8.0	< 0.001	I > II = III
3 yr	68.1 ± 10.8	61.0 ± 11.3	59.3 ± 5.8	< 0.001	I > II = III
P value ²	< 0.001	< 0.001	0.001		
P value ³	< 0.001	< 0.001	0.842		
<i>P</i> value ⁴	0.001	0.063	0.047		
WOMAC					
Preoperative	45.1 ± 11	41.9 ± 9.2	44.3 ± 12.2	0.275	
1 yr	11.0 ± 6.9	16.8 ± 8.5	17.6 ± 5.1	< 0.001	I > II = III
2 yr	8.4 ± 6.0	13.4 ± 8.2	17.3 ± 7.4	< 0.001	I > II = III
3 yr	6.5 ± 6.0	10.5 ± 5.6	12.6 ± 8.3	< 0.001	I > II = III
P value ²	< 0.001	< 0.001	0.001		
P value ³	< 0.001	0.001	0.607		
P value ⁴	0.003	0.002	0.018		
VAS					
Preoperative	7.6 ± 1.4	7.5 ± 1.1	7.7 ± 0.8	0.817	
1 yr	2.1 ± 1.7	3.0 ± 1.6	3.3 ± 1.2	0.002	I > II = III
2 yr	1.5 ± 1.4	2.7 ± 1.8	3.1 ± 1.2	< 0.001	I > II = III
3 yr	1.1 ± 1.5	2.0 ± 1.4	2.6 ± 0.9	< 0.001	I > II = III
P value ²	< 0.001	< 0.001	0.001		
P value ³	< 0.001	0.229	0.658		
P value ⁴	0.004	0.019	0.103		

Boldface indicates statistical significance (P < 0.05).

¹Kruskal-Wallis test.

²Wilcoxon signed-rank test: Preoperative vs 1 year postoperatively.

 3 Wilcoxon signed-rank test: 1 year postoperatively vs 2 years postoperatively.

⁴Wilcoxon signed-rank test: 2 years postoperatively *vs* 3 years postoperatively.

⁵Bonferroni adjustment using the Mann-Whitney U test. ICRS: International Cartilage Repair Society; IKDC: International Knee Documentation Committee; WOMAC: Western Ontario and McMaster Universities Osteoarthritis Index; VAS: Visual analog scales.

Table 3 Clinical outcomes according to trochlear lesion

	Trochlear lesion ($n = 73$)	No trochlear lesion ($n = 52$)	P value ¹		
IKDC					
Preoperative	29.3 ± 7.3	28.5 ± 7.6	0.794		
1 yr	56.7 ± 9.7	56.7 ± 9.7	0.960		
2 yr	61.6 ± 10.7	61.4 ± 9.5	0.916		
3 yr	64.7 ± 11	65.3 ± 11.4	0.493		
WOMAC					
Preoperative	44.8 ± 10.3	43.1 ± 11.1	0.288		
1 yr	13.8 ± 7.5	13.2 ± 8.2	0.471		
2 yr	10.7 ± 6.9	11.3 ± 8.5	0.958		
3 yr	8.4 ± 6.4	8.4 ± 6.8	0.755		
VAS					
Preoperative	7.8 ± 1.2	7.3 ± 1.3	0.046		
1 yr	2.6 ± 1.7	2.3 ± 1.6	0.331		
2 yr	2.1 ± 1.5	2.0 ± 1.7	0.555		
3 yr	1.6 ± 1.4	1.4 ± 1.6	0.203		

Boldface indicates statistical significance (P < 0.05).

¹Mann-Whitney U test. IKDC: International Knee Documentation Committee; WOMAC: Western Ontario and McMaster Universities Osteoarthritis Index;

VAS: Visual analog scales.

Table 4 Effect of age and lesion size on clinical outcomes

	Age (<i>n</i> = 125)				Lesion size (<i>n</i> = 125)			
	β	t	R ²	P value ¹	β	t	R ²	P value ¹
IKDC								
Pre-op	-0.128	-1.429	0.016	0.156	-0.148	-1.661	0.022	0.099
1 yr	-0.095	-1.053	0.009	0.294	-0.025	-0.282	0.001	0.779
2 yr	-0.053	-0.593	0.003	0.554	-0.120	-1.339	0.014	0.183
3 yr	0.049	0.549	0.002	0.584	0.024	0.266	0.001	0.791
WOMAC								
Pre-op	0.327	3.831	0.107	< 0.001	0.305	3.550	0.093	0.001
1 yr	0.173	1.945	0.030	0.054	0.040	0.440	0.002	0.661
2 yr	-0.005	-0.055	< 0.001	0.956	0.052	0.575	0.003	0.566
3 yr	-0.048	-0.532	0.002	0.595	-0.064	-0.716	0.004	0.475
VAS								
Pre-op	0.115	1.286	0.013	0.201	0.335	3.943	0.112	< 0.001
1 yr	0.114	1.278	0.013	0.204	0.113	1.266	0.013	0.208
2 yr	0.001	0.013	< 0.001	0.989	0.112	1.249	0.013	0.214
3 yr	-0.047	-0.519	0.002	0.605	0.164	1.842	0.027	0.068

Boldface indicates statistical significance ($P \le 0.05$).

¹Simple regression analysis. Pre-op: Preoperative; IKDC: International Knee Documentation Committee; WOMAC: Western Ontario and McMaster Universities Osteoarthritis Index; VAS: Visual analog scales.

ARTICLE HIGHLIGHTS

Research background

High tibial osteotomy (HTO) is widely used to treat medial compartment osteoarthritis (MCOA) of the knee with varus deformity. HTO reduces knee pain and improves knee function by decreasing the pressure in the medial compartment of the knee.

Research motivation

HTO alone offers excellent short- and mid-term outcomes; however, these outcomes tend to deteriorate over time. For further improvement in knee joint condition, cartilage regeneration can be combined with HTO. Autologous chondrocyte implantation (ACI), osteochondral autologous transplantation (OAT), and microfracture have been known to be effective therapies for articular cartilage regeneration, but they are not suitable in case of osteoarthritis (OA) therapy. Recently, mesenchymal stem cells (MSCs) have been identified as a new option in the field of cartilage regeneration for the treatment of OA patients. The MSCs isolated from human umbilical cord blood (hUCB-MSCs) demonstrate higher proliferation and chondrogenic capacity than other MSCs. Reports on the clinical application of hUCB-MSCs are scarce, and there are no studies examining the use of hUCB-MSCs with concomitant HTO.

Research objectives

This study aimed to evaluate clinical outcomes and cartilage regeneration *via* second-look arthroscopy after implantation of hUCB-MSCs with concomitant HTO, for treatment of osteoarthritic knee with varus deformity.

Research methods

A total of 125 patients were included in this study with an average age of 58.3 ± 6.8 years (range: 43-74 years). All the patients had a varus deformity of more than 5° and a full-thickness International Cartilage Repair Society (ICRS) grade IV articular-cartilage lesion of more than 4 cm² in the medial compartment of the knee. All patients underwent second-look arthroscopy during hardware removal. Cartilage regeneration was evaluated macroscopically using the ICRS grading system in second-look arthroscopy. We also assessed the effects of patient characteristics, such as trochlear lesions, patient age, and lesion size, using the patients' medical records.

Research results

The results obtained in this study show that cartilage was regenerated to ICRS grade III or better in all the cases after implantation of hUCB-MSCs with concomitant HTO. Regenerated cartilage



in the ICRS grades I, II, and III groups improved the clinical outcomes of these patients. The ICRS grade I group showed the best clinical outcomes among the three groups. Indeed, all the scores in the ICRS grade I group improved over time compared with those of the ICRS grade II and III groups. Although some patients presented with partially regenerated cartilage, none of the patients showed lack of cartilage regeneration (ICRS grade IV).

Research conclusions

Our results show that implantation of hUCB-MSCs with concomitant HTO is an effective treatment option for patients with medial compartment osteoarthritis (MCOA). In addition, our results also suggest that the presence of trochlear or large cartilage lesions, or advanced age of the patient, does not significantly affect clinical outcomes in patients with MCOA undergoing HTO with hUCB-MSC implantation.

REFERENCES

- Shiomi T, Nishii T, Tanaka H, Yamazaki Y, Murase K, Myoui A, Yoshikawa H, Sugano N. Loading and knee alignment have significant influence on cartilage MRI T2 in porcine knee joints. *Osteoarthritis Cartilage* 2010; 18: 902-908 [PMID: 20472084 DOI: 10.1016/j.joca.2010.05.002]
- 2 Cerejo R, Dunlop DD, Cahue S, Channin D, Song J, Sharma L. The influence of alignment on risk of knee osteoarthritis progression according to baseline stage of disease. *Arthritis Rheum* 2002; 46: 2632-2636 [PMID: 12384921 DOI: 10.1002/art.10530]
- 3 Glyn-Jones S, Palmer AJ, Agricola R, Price AJ, Vincent TL, Weinans H, Carr AJ. Osteoarthritis. Lancet 2015; 386: 376-387 [PMID: 25748615 DOI: 10.1016/S0140-6736(14)60802-3]
- 4 Goldring MB, Otero M. Inflammation in osteoarthritis. Curr Opin Rheumatol 2011; 23: 471-478 [PMID: 21788902 DOI: 10.1097/BOR.0b013e328349c2b1]
- 5 Yoon JR. Some Considerations in High Tibial Osteotomy. Knee Surg Relat Res 2018; 30: 273-274 [PMID: 30466248 DOI: 10.5792/ksrr.18.066]
- 6 Hui C, Salmon LJ, Kok A, Williams HA, Hockers N, van der Tempel WM, Chana R, Pinczewski LA. Long-term survival of high tibial osteotomy for medial compartment osteoarthritis of the knee. Am J Sports Med 2011; 39: 64-70 [PMID: 20833833 DOI: 10.1177/0363546510377445]
- 7 Jung WH, Takeuchi R, Chun CW, Lee JS, Ha JH, Kim JH, Jeong JH. Second-look arthroscopic assessment of cartilage regeneration after medial opening-wedge high tibial osteotomy. *Arthroscopy* 2014; 30: 72-79 [PMID: 24384273 DOI: 10.1016/j.arthro.2013.10.008]
- 8 **Tang WC**, Henderson IJ. High tibial osteotomy: long term survival analysis and patients' perspective. *Knee* 2005; **12**: 410-413 [PMID: 16046133 DOI: 10.1016/j.knee.2005.03.006]
- 9 Gstöttner M, Pedross F, Liebensteiner M, Bach C. Long-term outcome after high tibial osteotomy. Arch Orthop Trauma Surg 2008; 128: 111-115 [PMID: 17828411 DOI: 10.1007/s00402-007-0438-0]
- 10 Amendola A, Bonasia DE. Results of high tibial osteotomy: review of the literature. Int Orthop 2010; 34: 155-160 [PMID: 19838706 DOI: 10.1007/s00264-009-0889-8]
- 11 Wakitani S, Imoto K, Yamamoto T, Saito M, Murata N, Yoneda M. Human autologous culture expanded bone marrow mesenchymal cell transplantation for repair of cartilage defects in osteoarthritic knees. Osteoarthritis Cartilage 2002; 10: 199-206 [PMID: 11869080 DOI: 10.1053/joca.2001.0504]
- 12 Kumagai K, Akamatsu Y, Kobayashi H, Kusayama Y, Saito T. Mosaic Osteochondral Autograft Transplantation Versus Bone Marrow Stimulation Technique as a Concomitant Procedure With Opening-Wedge High Tibial Osteotomy for Spontaneous Osteonecrosis of the Medial Femoral Condyle. *Arthroscopy* 2018; 34: 233-240 [PMID: 29102568 DOI: 10.1016/j.arthro.2017.08.244]
- 13 Ferruzzi A, Buda R, Cavallo M, Timoncini A, Natali S, Giannini S. Cartilage repair procedures associated with high tibial osteotomy in varus knees: clinical results at 11 years' follow-up. *Knee* 2014; 21: 445-450 [PMID: 24507767 DOI: 10.1016/j.knee.2013.11.013]
- 14 Matsunaga D, Akizuki S, Takizawa T, Yamazaki I, Kuraishi J. Repair of articular cartilage and clinical outcome after osteotomy with microfracture or abrasion arthroplasty for medial gonarthrosis. *Knee* 2007; 14: 465-471 [PMID: 17822904 DOI: 10.1016/j.knee.2007.06.008]
- 15 Franceschi F, Longo UG, Ruzzini L, Marinozzi A, Maffulli N, Denaro V. Simultaneous arthroscopic implantation of autologous chondrocytes and high tibial osteotomy for tibial chondral defects in the varus knee. *Knee* 2008; 15: 309-313 [PMID: 18541430 DOI: 10.1016/j.knee.2008.04.007]
- 16 Schuster P, Schulz M, Mayer P, Schlumberger M, Immendoerfer M, Richter J. Open-Wedge High Tibial Osteotomy and Combined Abrasion/Microfracture in Severe Medial Osteoarthritis and Varus Malalignment: 5-Year Results and Arthroscopic Findings After 2 Years. *Arthroscopy* 2015; **31**: 1279-1288 [PMID: 25861712 DOI: 10.1016/j.arthro.2015.02.010]
- 17 Jung WH, Takeuchi R, Chun CW, Lee JS, Jeong JH. Comparison of results of medial opening-wedge high tibial osteotomy with and without subchondral drilling. *Arthroscopy* 2015; 31: 673-679 [PMID: 25633816 DOI: 10.1016/j.arthro.2014.11.035]
- 18 Goyal D, Keyhani S, Lee EH, Hui JH. Evidence-based status of microfracture technique: a systematic review of level I and II studies. *Arthroscopy* 2013; 29: 1579-1588 [PMID: 23992991 DOI: 10.1016/j.arthro.2013.05.027]
- 19 Mithoefer K, McAdams T, Williams RJ, Kreuz PC, Mandelbaum BR. Clinical efficacy of the microfracture technique for articular cartilage repair in the knee: an evidence-based systematic analysis. *Am J Sports Med* 2009; 37: 2053-2063 [PMID: 19251676 DOI: 10.1177/0363546508328414]
- 20 Martin JA, Buckwalter JA. The role of chondrocyte senescence in the pathogenesis of osteoarthritis and in limiting cartilage repair. J Bone Joint Surg Am 2003; 85-A Suppl 2: 106-110 [PMID: 12721352 DOI: 10.2106/00004623-200300002-00014]
- 21 Saw KY, Anz A, Jee CS, Ng RC, Mohtarrudin N, Ragavanaidu K. High Tibial Osteotomy in Combination With Chondrogenesis After Stem Cell Therapy: A Histologic Report of 8 Cases. *Arthroscopy* 2015; 31: 1909-1920 [PMID: 26008951 DOI: 10.1016/j.arthro.2015.03.038]
- 22 Kim YS, Kwon OR, Choi YJ, Suh DS, Heo DB, Koh YG. Comparative Matched-Pair Analysis of the Injection Versus Implantation of Mesenchymal Stem Cells for Knee Osteoarthritis. *Am J Sports Med* 2015; 43: 2738-2746 [PMID: 26337418 DOI: 10.1177/0363546515599632]
- 23 Wong KL, Lee KB, Tai BC, Law P, Lee EH, Hui JH. Injectable cultured bone marrow-derived

mesenchymal stem cells in varus knees with cartilage defects undergoing high tibial osteotomy: a prospective, randomized controlled clinical trial with 2 years' follow-up. *Arthroscopy* 2013; **29**: 2020-2028 [PMID: 24286801 DOI: 10.1016/j.arthro.2013.09.074]

- 24 Koh YG, Kwon OR, Kim YS, Choi YJ. Comparative outcomes of open-wedge high tibial osteotomy with platelet-rich plasma alone or in combination with mesenchymal stem cell treatment: a prospective study. *Arthroscopy* 2014; 30: 1453-1460 [PMID: 25108907 DOI: 10.1016/j.arthro.2014.05.036]
- 25 Caplan AI. Why are MSCs therapeutic? New data: new insight. J Pathol 2009; 217: 318-324 [PMID: 19023885 DOI: 10.1002/path.2469]
- 26 Wu L, Leijten JC, Georgi N, Post JN, van Blitterswijk CA, Karperien M. Trophic effects of mesenchymal stem cells increase chondrocyte proliferation and matrix formation. *Tissue Eng Part A* 2011; 17: 1425-1436 [PMID: 21247341 DOI: 10.1089/ten.TEA.2010.0517]
- 27 de Windt TS, Saris DB, Slaper-Cortenbach IC, van Rijen MH, Gawlitta D, Creemers LB, de Weger RA, Dhert WJ, Vonk LA. Direct Cell-Cell Contact with Chondrocytes Is a Key Mechanism in Multipotent Mesenchymal Stromal Cell-Mediated Chondrogenesis. *Tissue Eng Part A* 2015; 21: 2536-2547 [PMID: 26166387 DOI: 10.1089/ten.TEA.2014.0673]
- 28 Caplan AI. Adult mesenchymal stem cells for tissue engineering versus regenerative medicine. J Cell Physiol 2007; 213: 341-347 [PMID: 17620285 DOI: 10.1002/jcp.21200]
- 29 Shin YS, Yoon JR, Kim HS, Lee SH. Intra-Articular Injection of Bone Marrow-Derived Mesenchymal Stem Cells Leading to Better Clinical Outcomes without Difference in MRI Outcomes from Baseline in Patients with Knee Osteoarthritis. *Knee Surg Relat Res* 2018; 30: 206-214 [PMID: 29983008 DOI: 10.5792/ksrr.17.201]
- 30 Freitag J, Bates D, Boyd R, Shah K, Barnard A, Huguenin L, Tenen A. Mesenchymal stem cell therapy in the treatment of osteoarthritis: reparative pathways, safety and efficacy - a review. *BMC Musculoskelet Disord* 2016; 17: 230 [PMID: 27229856 DOI: 10.1186/s12891-016-1085-9]
- 31 Yubo M, Yanyan L, Li L, Tao S, Bo L, Lin C. Clinical efficacy and safety of mesenchymal stem cell transplantation for osteoarthritis treatment: A meta-analysis. *PLoS One* 2017; 12: e0175449 [PMID: 28448518 DOI: 10.1371/journal.pone.0175449]
- 32 Subramanian A, Shu-Uin G, Kae-Siang N, Gauthaman K, Biswas A, Choolani M, Bongso A, Chui-Yee F. Human umbilical cord Wharton's jelly mesenchymal stem cells do not transform to tumor-associated fibroblasts in the presence of breast and ovarian cancer cells unlike bone marrow mesenchymal stem cells. *J Cell Biochem* 2012; 113: 1886-1895 [PMID: 22234854 DOI: 10.1002/jcb.24057]
- 33 Park YB, Song M, Lee CH, Kim JA, Ha CW. Cartilage repair by human umbilical cord blood-derived mesenchymal stem cells with different hydrogels in a rat model. *J Orthop Res* 2015; 33: 1580-1586 [PMID: 26019012 DOI: 10.1002/jor.22950]
- 34 Chung JY, Song M, Ha CW, Kim JA, Lee CH, Park YB. Comparison of articular cartilage repair with different hydrogel-human umbilical cord blood-derived mesenchymal stem cell composites in a rat model. *Stem Cell Res Ther* 2014; 5: 39 [PMID: 24646697 DOI: 10.1186/scrt427]
- 35 Kern S, Eichler H, Stoeve J, Klüter H, Bieback K. Comparative analysis of mesenchymal stem cells from bone marrow, umbilical cord blood, or adipose tissue. *Stem Cells* 2006; 24: 1294-1301 [PMID: 16410387 DOI: 10.1634/stemcells.2005-0342]
- 36 Lee M, Jeong SY, Ha J, Kim M, Jin HJ, Kwon SJ, Chang JW, Choi SJ, Oh W, Yang YS, Kim JS, Jeon HB. Low immunogenicity of allogeneic human umbilical cord blood-derived mesenchymal stem cells in vitro and in vivo. *Biochem Biophys Res Commun* 2014; **446**: 983-989 [PMID: 24657442 DOI: 10.1016/j.bbrc.2014.03.051]
- 37 Ha CW, Park YB, Chung JY, Park YG. Cartilage Repair Using Composites of Human Umbilical Cord Blood-Derived Mesenchymal Stem Cells and Hyaluronic Acid Hydrogel in a Minipig Model. Stem Cells Transl Med 2015; 4: 1044-1051 [PMID: 26240434 DOI: 10.5966/sctm.2014-0264]
- 38 Park YB, Ha CW, Lee CH, Yoon YC, Park YG. Cartilage Regeneration in Osteoarthritic Patients by a Composite of Allogeneic Umbilical Cord Blood-Derived Mesenchymal Stem Cells and Hyaluronate Hydrogel: Results from a Clinical Trial for Safety and Proof-of-Concept with 7 Years of Extended Follow-Up. Stem Cells Transl Med 2017; 6: 613-621 [PMID: 28191757 DOI: 10.5966/sctm.2016-0157]
- 39 Song JS, Hong KT, Kim NM, Jung JY, Park HS, Lee SH, Cho YJ, Kim SJ. Implantation of allogenic umbilical cord blood-derived mesenchymal stem cells improves knee osteoarthritis outcomes: Two-year follow-up. *Regen Ther* 2020; 14: 32-39 [PMID: 31988992 DOI: 10.1016/j.reth.2019.10.003]
- 40 Brittberg M, Winalski CS. Evaluation of cartilage injuries and repair. J Bone Joint Surg Am 2003; 85-A Suppl 2: 58-69 [PMID: 12721346 DOI: 10.2106/00004623-20030002-00008]
- 41 Schiphof D, Boers M, Bierma-Zeinstra SM. Differences in descriptions of Kellgren and Lawrence grades of knee osteoarthritis. *Ann Rheum Dis* 2008; 67: 1034-1036 [PMID: 18198197 DOI: 10.1136/ard.2007.079020]
- 42 Han SB, Bae JH, Lee SJ, Jung TG, Kim KH, Kwon JH, Nha KW. Biomechanical properties of a new anatomical locking metal block plate for opening wedge high tibial osteotomy: uniplane osteotomy. *Knee* Surg Relat Res 2014; 26: 155-161 [PMID: 25229045 DOI: 10.5792/ksrr.2014.26.3.155]
- 43 Lee DH, Han SB, Oh KJ, Lee JS, Kwon JH, Kim JI, Patnaik S, Shetty GM, Nha KW. The weight-bearing scanogram technique provides better coronal limb alignment than the navigation technique in open high tibial osteotomy. *Knee* 2014; 21: 451-455 [PMID: 23041300 DOI: 10.1016/j.knee.2012.09.003]
- 44 Irrgang JJ, Anderson AF, Boland AL, Harner CD, Kurosaka M, Neyret P, Richmond JC, Shelborne KD. Development and validation of the international knee documentation committee subjective knee form. *Am J Sports Med* 2001; 29: 600-613 [PMID: 11573919 DOI: 10.1177/03635465010290051301]
- 45 McConnell S, Kolopack P, Davis AM. The Western Ontario and McMaster Universities Osteoarthritis Index (WOMAC): a review of its utility and measurement properties. *Arthritis Rheum* 2001; 45: 453-461 [PMID: 11642645 DOI: 10.1002/1529-0131(200110)45:5<453::aid-art365>3.0.co;2-w]
- 46 Bosnakovski D, Mizuno M, Kim G, Takagi S, Okumura M, Fujinaga T. Chondrogenic differentiation of bovine bone marrow mesenchymal stem cells (MSCs) in different hydrogels: influence of collagen type II extracellular matrix on MSC chondrogenesis. *Biotechnol Bioeng* 2006; 93: 1152-1163 [PMID: 16470881 DOI: 10.1002/bit.20828]
- 47 Jeong SY, Kim DH, Ha J, Jin HJ, Kwon SJ, Chang JW, Choi SJ, Oh W, Yang YS, Kim G, Kim JS, Yoon JR, Cho DH, Jeon HB. Thrombospondin-2 secreted by human umbilical cord blood-derived mesenchymal stem cells promotes chondrogenic differentiation. *Stem Cells* 2013; 31: 2136-2148 [PMID: 23843355 DOI: 10.1002/stem.1471]
- 48 Park YB, Ha CW, Kim JA, Han WJ, Rhim JH, Lee HJ, Kim KJ, Park YG, Chung JY. Single-stage cellbased cartilage repair in a rabbit model: cell tracking and in vivo chondrogenesis of human umbilical cord

blood-derived mesenchymal stem cells and hyaluronic acid hydrogel composite. *Osteoarthritis Cartilage* 2017; **25**: 570-580 [PMID: 27789339 DOI: 10.1016/j.joca.2016.10.012]

- 49 Jo CH, Chai JW, Jeong EC, Oh S, Shin JS, Shim H, Yoon KS. Intra-articular Injection of Mesenchymal Stem Cells for the Treatment of Osteoarthritis of the Knee: A 2-Year Follow-up Study. Am J Sports Med 2017; 45: 2774-2783 [PMID: 28746812 DOI: 10.1177/0363546517716641]
- 50 Goshima K, Sawaguchi T, Shigemoto K, Iwai S, Nakanishi A, Ueoka K. Patellofemoral Osteoarthritis Progression and Alignment Changes after Open-Wedge High Tibial Osteotomy Do Not Affect Clinical Outcomes at Mid-term Follow-up. *Arthroscopy* 2017; 33: 1832-1839 [PMID: 28633973 DOI: 10.1016/j.arthro.2017.04.007]
- 51 Kim KI, Kim DK, Song SJ, Lee SH, Bae DK. Medial Open-Wedge High Tibial Osteotomy May Adversely Affect the Patellofemoral Joint. *Arthroscopy* 2017; 33: 811-816 [PMID: 28043753 DOI: 10.1016/j.arthro.2016.09.034]
- 52 Baker N, Boyette LB, Tuan RS. Characterization of bone marrow-derived mesenchymal stem cells in aging. Bone 2015; 70: 37-47 [PMID: 25445445 DOI: 10.1016/j.bone.2014.10.014]
- 53 Wu LW, Wang YL, Christensen JM, Khalifian S, Schneeberger S, Raimondi G, Cooney DS, Lee WP, Brandacher G. Donor age negatively affects the immunoregulatory properties of both adipose and bone marrow derived mesenchymal stem cells. *Transpl Immunol* 2014; **30**: 122-127 [PMID: 24632513 DOI: 10.1016/j.trim.2014.03.001]
- 54 Choudhery MS, Badowski M, Muise A, Pierce J, Harris DT. Donor age negatively impacts adipose tissue-derived mesenchymal stem cell expansion and differentiation. *J Transl Med* 2014; 12: 8 [PMID: 24397850 DOI: 10.1186/1479-5876-12-8]





Published by Baishideng Publishing Group Inc 7041 Koll Center Parkway, Suite 160, Pleasanton, CA 94566, USA Telephone: +1-925-3991568 E-mail: bpgoffice@wjgnet.com Help Desk: https://www.f6publishing.com/helpdesk https://www.wjgnet.com



© 2020 Baishideng Publishing Group Inc. All rights reserved.